International Journal of Advanced Biochemistry Research



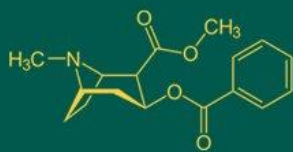

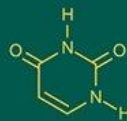

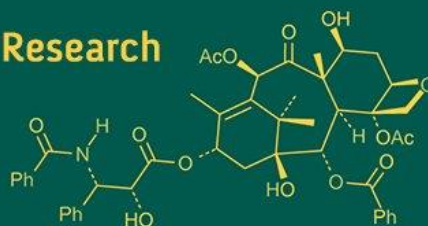

ISSN Print: 2617-4693
ISSN Online: 2617-4707
NAAS Rating (2025): 5.29
IJABR 2025; 9(9): 119-121
www.biochemjournal.com
Received: 13-07-2025
Accepted: 17-08-2025

Rakesh Sharma
In-Service Ph.D. Scholar,
Animal Biotechnology Centre,
NDVSU, Jabalpur, M.P., India

Mohan Singh Thakur
Professor and Director, Animal
Biotechnology Centre, NDVSU,
Jabalpur, M.P., India

Bikas R Prusty
Assistant Professor, Animal
Biotechnology Centre, NDVSU,
Jabalpur, M.P., India

Anju Nayak
Professor, Department of
Veterinary Microbiology,
NDVSU, Jabalpur, M.P., India

Sanjay Shukla
Assistant Professor, Department
of Veterinary Microbiology,
NDVSU, Jabalpur, M.P., India

Kajal K Jadav
Assistant Professor, SWFH,
NDVSU, Jabalpur, M.P., India

Kush Shrivastav
Assistant Professor, Animal
Biotechnology Centre, NDVSU,
Jabalpur, M.P., India

Tripti Jain
Assistant Professor, Animal
Biotechnology Centre, NDVSU,
Jabalpur, M.P., India

Ankur Singh
Ph.D Scholar, Animal
Biotechnology Centre, NDVSU,
Jabalpur, M.P., India

Pallavi Pandey
Lab Assistant, Animal
Biotechnology Centre, NDVSU,
Jabalpur, M.P., India

Corresponding Author:
Mohan Singh Thakur
Professor and Director, Animal
Biotechnology Centre, NDVSU,
Jabalpur, M.P., India

Hexon gene based molecular detection of fowl adenovirus associated inclusion body hepatitis in commercial broiler chicken

Rakesh Sharma, Mohan Singh Thakur, Bikas R Prusty, Anju Nayak, Sanjay Shukla, Kajal K Jadav, Kush Shrivastav, Tripti Jain, Ankur Singh and Pallavi Pandey

DOI: <https://www.doi.org/10.33545/26174693.2025.v9.i9b.5542>

Abstract

Inclusion body hepatitis (IBH), caused by fowl adenoviruses, is an economically important poultry disease that causes substantial economic losses to the world poultry industry. The avian adenovirus was first isolated from an outbreak of respiratory disease in quail (Olson, 1950). Aviadenoviruses affect birds, particularly chickens, ducks, geese, turkeys and pheasants. There are total 12 serotypes of Fowl adenovirus viz. FAdV-1, FAdV-2, FAdV-3, FAdV-4, FAdV-5, FAdV-6, FAdV-7, FAdV-8a, FAdV-8b, FAdV-9, FAdV-10 and FAdV-11 which were classified on the basis of restriction fragment length polymorphism (RFLP) profile and sequencing data (Benkoet *et al.*, 2000). FAdV-11 is one of the primary causative agents for IBH and the disease has been reported in many countries worldwide. Recently, inclusion body hepatitis outbreaks have been increasingly reported, particularly in broiler flocks, in different regions of India, i.e., Uttar Pradesh, Madhya-Pradesh, Maharashtra, Andhra Pradesh, Karnataka, Tamil Nadu, Kerala, Odisha, West Bengal, Chhattisgarh and Mizoram (Gupta *et al.*, 2007, Asthana *et al.*, 2013, Suohu and Rajkhowa, 2021, Chitradevi *et al.*, 2021). On 01/12/2024, in a well-organized poultry farm in Jabalpur region of Madhya-Pradesh, mortality was reported in a 36-day old broiler flock with capacity of 5400 birds in house. Visited Farm and based on the symptoms and postmortem examination of dead birds, inclusion body hepatitis was suspected in affected flock. Samples were collected for further diagnosis. On microscopic examination, large basophilic intranuclear inclusion bodies were present in hepatocytes which was suggestive of IBH. Polymerase Chain Reaction (PCR) was done using 897 bp hexon gene for confirmative diagnosis.

Keywords: Fowl adenovirus, IBH, intranuclear inclusion bodies, PCR

Introduction

Infection with fowl adenoviruses (FAdVs) can cause a range of syndromes in chicken, such as inclusion body hepatitis (IBH) and hepatitis-hydropericardium syndrome (HHS), resulting in substantial economic losses due to mortality and growth retardation in poultry around the world (Schachner *et al.*, 2018) ^[14]. The majority of FAdVs that cause IBH are serotypes FAdV-2, FAdV-11 (FAdV D), FAdV-8a and FAdV-8b (FAdVE) (Absalon *et al.*, 2017) ^[1]. Helmboldt and Frazier (1963) defined the first case of IBH in chickens as an “acute hepatic catastrophe” due to the severity of liver injury in the affected chickens. In chickens, the disease spread both vertically and horizontally, resulting in an array of diseases (Schachner *et al.*, 2018) ^[14]. It primarily infects broilers of 1 to 5 weeks of age and occasionally layer and breeder pullets aged 10 to 20 weeks. In broilers it causes sudden increase in mortality from slight increase to over 30% (Dhahiya *et al.*, 2002) ^[5] and may reach up to 80% in presence of immunosuppressive factors (Kumar *et al.*, 2003) ^[8], whereas the mortality rate for broiler breeder chickens was 2.5% at the 7-8-week age range (Philippe *et al.*, 2005) ^[12].

Postmortem examination and sample collection

Affected birds at the farm displayed symptoms such as ruffled feathers, red-tinged faeces including undigested feed, nasal discharge, head swelling, lameness in some of birds, dullness, depression, and odd respiratory sounds. On post-mortem examination of 15 birds, it was observed that liver was friable, pale, enlarged with haemorrhagic spots over the

surface, spleen enlarged, kidneys were congested with white urate deposits in ureters, pericardial fluid was present in excess with Leechi shaped heart, proventriculus was enlarged with haemorrhagic spots inside, misshapen gizzard and enteritis (Fig.1 and 2). There was approximately 15% mortality which continued for 15 days. Liver tissue samples were collected for histopathology and PCR from ten dead birds. 1 cm³ liver tissues were preserved in 10% neutral buffered formalin which were studied histologically using Haematoxylin and Eosin staining (Suvarna *et al.*, 2019) [16]. The tissue samples were also preserved at -80 °C for molecular screening by Polymerase Chain Reaction (PCR).

DNA isolation and polymerase chain reaction

DNA was extracted from liver tissues by standard phenol-chloroform method. Quality and quantity check of extracted DNA was done using Nanodrop system (Fig.3). The confirmative diagnosis was done using PCR by targeting hexon gene of Fowl adenoviruses (FAdV). The primer pair

FP: 5'-CAARTTCAGRCAGACGGT-3' and RP: 5'-TAGTGATGMC GSGACATCAT-3' was used as per the previous study by Ottiger (2010) [11] and Meulemans *et al.* (2001) [9].

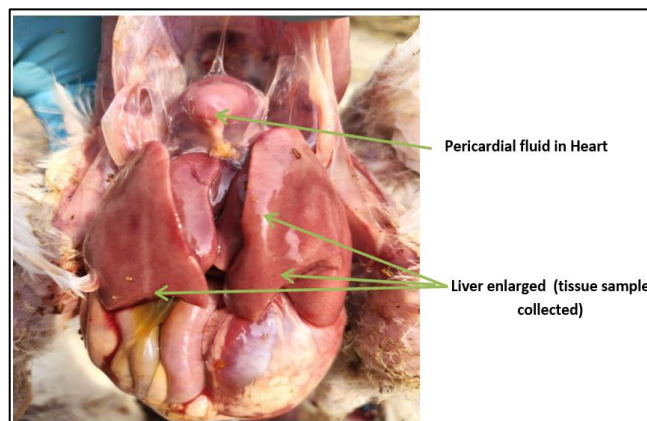

Fig 1: Liver enlarged, pale and heart having pericardial fluid

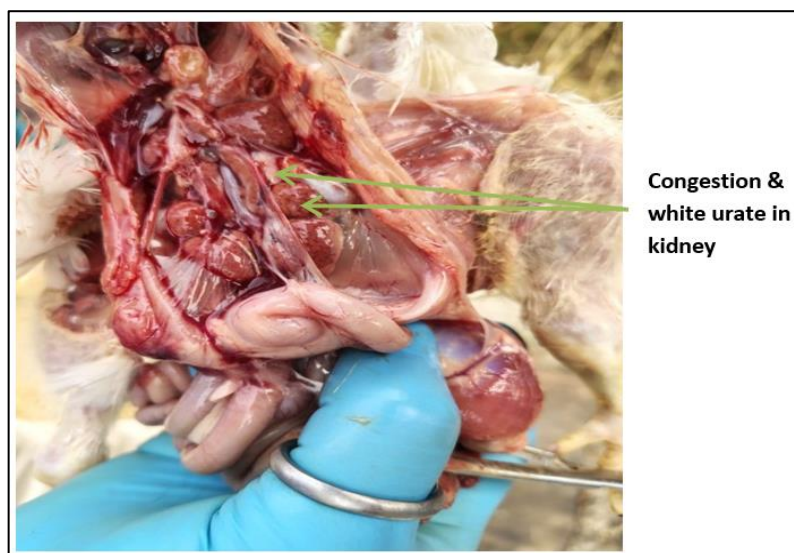

Fig 2: Kidneys congested and having white urate deposits

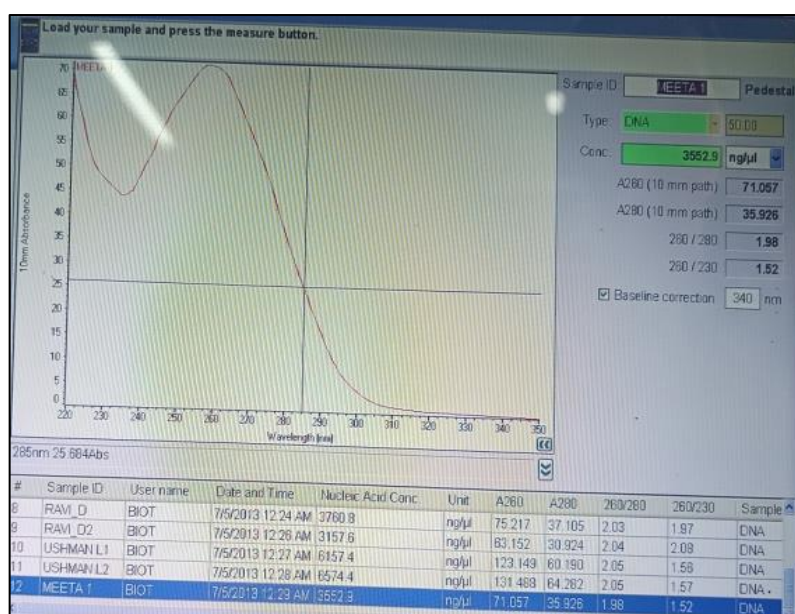

Fig 3: Quantification of DNA by Nanodrop Spectrophotometer

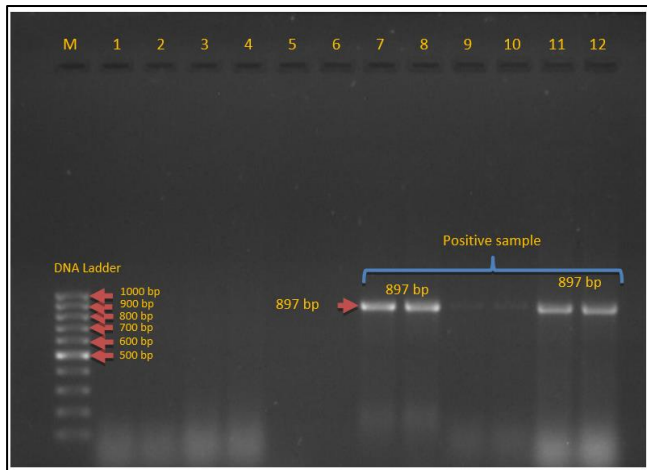

Fig 4: PCR product visualized on 1.2% agarose gel electrophoresis confirmed positive for FAdV with amplicon size 897

Amplification of 897 bp in hexon gene L1 variable region was done by primer pair hexon A and hexon B using suitable PCR reaction mixture and protocol with Ta 56 °C. Hexon protein is the primary surface protein of adenoviruses which contains antigenic determinants that are type, group and subgroup specific (Russell, 2009) [13]. The PCR products were visualized by 1.2% agarose gel electrophoresis in Geldoc system (Fig.4). Liver samples were positive for FAdV with amplicon size of 897 bp and thus the cases are confirmed as IBH.

Results

In the present study, inclusion body disease (IBH) was suspected on the basis of symptoms and postmortem examination in a commercial broiler flock of 5400 capacity in Jabalpur, Madhya-Pradesh, India. IBH was confirmed by histopathology and Hexon gene specific polymerase chain reaction. Basophilic intranuclear inclusion bodies were found in hepatocytes on histopathological examination and 897 bp amplicon fragment was seen in agarose gel electrophoresis, which was suggestive of FAdV associated IBH infection.

Conclusion

This study confirms the IBH in broiler chicken at a poultry farm by histopathological and molecular diagnosis. PCR was found to be a highly specific diagnostic tool for confirmative diagnosis of the disease, as IBH is misdiagnosed with other viral diseases and toxicity. IBH alone can cause higher mortality in affected poultry flock, but when mixed infected with other immunosuppressive factors, mortality will increase to a higher rate. Prophylactic vaccination and strict biosecurity measures should be followed to keep the disease away from the farm. It is recommended that more research be done to identify the IBH serotype in each outbreak to develop effective vaccines and stop the spread of infection.

Acknowledgement

The help provided by Department of Animal Husbandry and Dairy, Bhopal, M. P., Animal biotechnology Centre and NDVSU, Jabalpur, M.P. is acknowledged.

Conflict of interest

The authors declare that they have no conflict of interest.

References

1. Absalon AE, Morales-Garzon A, Vera-Hernandez PF, Cortes-Espinosa DV, Uribe-Ochoa SM, Garcia LJ, *et al.* Complete genome sequence of a non-pathogenic strain of fowl adenovirus serotype 11: Minimal genomic differences between pathogenic and non-pathogenic viruses. *Virol J.* 2017;501:63-69.
2. Asthana M, Chandra R, Kumar R. Hydropericardium syndrome: Current status and future developments. *Arch Virol.* 2013;158(5):921-931.
3. Benko M, Harrach B, Russell WC. Adenoviridae. In: van Regenmortel MHV, Fauquet CM, Bishop DHL, Carstens EB, Estes MK, Lemon SM, Maniloff J, Mayo MA, McGeoch DJ, Pringle CR, Wickner EB, editors. *Virus taxonomy: classification and nomenclature of viruses. 7th report of the International Committee on Taxonomy of Viruses.* San Diego (CA): Academic Press; 2000. p. 227-238.
4. Chitradevi S, Sukumar K, Suresh P, Balasubramaniam GA, Kannan D. Molecular typing and pathogenicity assessment of fowl adenovirus associated with inclusion body hepatitis in chicken from India. *Trop Anim Health Prod.* 2021;53:1-12.
5. Dhahiya S, Srivastava RN, Hess M, Gulati BR. Fowl adenovirus serotype 4 associated with outbreaks of infectious hydropericardium in Haryana. *Avian Dis.* 2002;46:230-233.
6. Gupta N, Ali SL, Shakya S. Pathology of spontaneous liver affections in chickens. *Indian J Anim Res.* 2007;41(4):311-312.
7. Helmboldt CF, Frazier MN. Avian hepatic inclusion bodies of unknown significance. *Avian Dis.* 1963;7:446-450.
8. Kumar R, Chandra R, Shukla SK. Isolation of etiological agent of hydropericardium syndrome in chicken embryo liver cell culture and its serological characterization. *Indian J Biol.* 2003;41:821-826.
9. Meulemans G, Boschmans M, Van den Berg TP, Decaesstecker M. Polymerase chain reaction combined with restriction enzyme analysis for detection and differentiation of fowl adenoviruses. *Avian Pathol.* 2001;30:655-660.
10. Olson NO. A respiratory disease (bronchitis) of quail caused by a virus. *Proc 54th Annu Meet US Livestock Sanit Assoc.* 1950;171-174.
11. Ottiger HP. Development, standardization and assessment of PCR systems for purity testing of avian viral vaccines. *Biologicals.* 2010;38:381-388.
12. Philippe C, Grgic H, Nagy É. Inclusion body hepatitis in young broiler breeders associated with a serotype 2 adenovirus in Ontario, Canada. *J Appl Poult Res.* 2005;14:588-593.
13. Russell WC. Adenoviruses: update on structure and function. *J Gen Virol.* 2009;90:1-20.
14. Schachner A, Matos M, Grafl B, Hess M. Fowl adenovirus-induced diseases and strategies for their control: A review on the current global situation. *Avian Pathol.* 2018;47:111-126.
15. Suohu S, Rajkhowa TK. Prevalence and molecular diagnosis of hydropericardium hepatitis syndrome in the poultry population of Mizoram, India. *Indian J Anim Res.* 2021;55(1):96-100.
16. Suvarna SK, Layton C, Bancroft JD. *Bancroft's theory and practice of histological techniques.* 8th ed. Amsterdam: Elsevier; 2019. p. 73-83.